

Novel *LAMA2* Gene Mutations Associated with Merosin-Deficient Congenital Muscular Dystrophy

Feyzollah Hashemi-Gorji¹, Vahid Reza Yassaee¹, Parisa Dashti² and Mohammad Miryounesi^{1*}

¹Genomic Research Center, Shahid Beheshti University of Medical Sciences, Tehran, Iran; ²Immunology, Asthma and Allergy Research Institute, Tehran University of Medical Sciences, Tehran, Iran

Received 30 August 2017; revised 14 March 2018; accepted 17 March 2018

ABSTRACT

Background: Merosin-deficient congenital muscular dystrophy (MDC1A) is a rare autosomal recessive genetic disease occurred due to mutations in the *LAMA2* gene. This study investigated the molecular genetics of three Iranian MDC1A patients who manifested hypotonia, muscle weakness at birth, elevated levels of creatine kinase, and normal magnetic resonance imaging before the age of six months. **Methods:** Peripheral blood samples were collected from three unrelated patients and their families after obtaining informed written consents. Genomic DNA was extracted and sequenced using next-generation sequencing, followed by Sanger confirmation. **Results:** Sequencing results revealed a known missense mutation, c.8665G>A, and two novel heterozygous sequencing variants affecting splicing, c.397-4_c.478del and c.7452-1G>A, in the *LAMA2* gene. Reverse transcriptase-PCR analysis showed that a new intronic variant, c.7452-1G>A, produced aberrant splicing pattern in the patient. **Conclusion:** This study expands the mutation spectrum of *LAMA2* and assists in the diagnosis, genetic counseling, and prenatal diagnosis of the affected families. **DOI: 10.29252/ibj.22.6.408**

Keywords: Creatine Kinase, Genetic counseling, Mutation, Reverse transcriptase polymerase chain reaction

Corresponding Author: Mohammad Miryounesi

Genomic Research Center, Shahid Beheshti University of Medical Sciences, Tehran 1985717413, Iran; Tel.: (+98-21) 22439959;

Fax: (+98-21) 22439961; E-mail: miryounesi@sbmu.ac.ir

INTRODUCTION

Merosin-deficient congenital muscular dystrophy (MDCMD, CMD, MDC1A) is a rare autosomal recessive genetic disease involving the central and peripheral nervous system in the childhood (OMIM: 607855)^[1]. MDC1A is common in China and Western countries^[2,3]. Affected infants present with muscle weakness, hypotonia, failure to thrive, poor suck and cry, and delayed motor development^[4,5]. A previous study has shown a correlation between the levels of merosin expression and clinical severity^[6]. The disorder is caused by the mutations in the *LAMA2* (Gene ID: 3908, OMIM: 156225) on chromosome 6q22, which encodes the $\alpha 2$ chain subunit of laminin 2 (merosin) and laminin 4 (s-merosin)^[7]. A recessive mutation in this gene also

causes a wide phenotypic spectrum of *LAMA2*-related muscular dystrophy from a severe early-onset CMD to a mild later childhood-onset limb-girdle type muscular dystrophy^[8-10]. Signs and symptoms in early-onset *LAMA2*-related muscular dystrophy (early-onset *LAMA2* MD) appears at birth or within the first few months of life, including contractures of the large joints, profound hypotonia, poor spontaneous movement, and severe muscle weakness. Diagnosis of early-onset *LAMA2* MD is based on clinical examination, high serum creatine kinase (CK) concentrations, merosin deficiency detected by immunohistochemical staining of muscle or skin biopsy, and white matter changes on brain MRI. Clinical manifestation in late-onset *LAMA2* MD are similar to a group of muscle disorders classified as limb-girdle muscular dystrophies and are milder than

in the early-onset type. Late-onset *LAMA2* MD has clinical overlap with Emery-Dreifuss myopathy due to elbow contractures, high serum CK concentrations, and prominent spinal rigidity; however, major cardiac involvement is absent in *LAMA2* MD^[11]. Muscular dystrophies are a group of heterogeneous disorders that have overlapping clinical symptoms, which may lead to misdiagnosis. The efficiency of the next-generation sequencing (NGS) had previously been reported for the molecular diagnosis of the CMD, based on clinical and laboratory findings^[12-14]. It has been shown that NGS-targeted panels of 40 genes can be a useful approach to identify causative variants in CMDs^[13]. However, this method is not cost-effective when there is a clinical overlap. A previous report from Iran showed an improved diagnostic yield of neuromuscular disorders applying clinical exome sequencing^[14]. In this study, we aimed to investigate the molecular genetics of three unrelated Iranian MDC1A patients using whole exome sequencing (WES) method, followed by data analysis of known CMD genes.

MATERIALS AND METHODS

This study was approved by the Ethics Committee of the Deputy of Research Affairs, Shahid Beheshti University of Medical Sciences (Tehran, Iran). Three patients who participated in this study were from unrelated Iranian families upon previous diagnosis/suspicion of merosin deficiency. Blood samples were collected from the patients and the parents after obtaining their informed written consents. Genomic DNA was extracted using conventional salting-out protocol^[15]. WES was performed by Macrogen Inc. (Seoul, Korea) and sequenced on illumine HiSeq 4000 at the mean coverage of 100×. The DNA samples were prepared according to an Agilent SureSelect Target Enrichment Kit preparation guide. The SureSelect Target Enrichment workflow was used to capture the regions of interest, enriching

them out of an NGS genomic fragment library guide, followed by paired-end sequencing. The sequencing read was aligned and mapped to hg19 from UCSC Genome Browser (<https://genome.ucsc.edu>), and the variants were annotated and filtered using a custom bioinformatics pipeline for *LAMA2* gene in first step and 62 genes in the next step, as previously described in detail^[14]. In this study, variants with minimum allele frequency (MAF > 0.001) were excluded. Only, rare variants (MAF < 0.001 or new) with nonsense, nonsynonymous, splice site, and insertion and deletion variants in known or related genes to merosin deficiency disorders were selected for interpretation.

Identified pathogenic variants were confirmed in the patients and segregated within the families using specific primer pairs and Sanger sequencing (Table 1). For analysis of splicing mutation, cDNAs were synthesized using PrimeScript RT reagent kit (TAKARA, Japan) after the extraction of total RNAs from peripheral blood using TRIzol® reagent (Qiagen, USA) following the manufacturer's protocol. Then the partial-length *LAMA2* cDNA was amplified by reverse transcription-PCR (RT-PCR) using one specific primer pair cDNA-F and cDNA-R (Table 1), followed by 2.5% agarose gel electrophoresis. All primers and sequencing results were designed and analyzed using Gene Runner 6.2.07-Beta and Chromas 2.4, respectively. The mutations nomenclature was based on the cDNA nucleotide position, according to the *LAMA2* genomic sequence in the GenBank database (NM_000426.3) and Mutalyzer 2.0.21 (<https://www.mutalyzer.nl>) (Table 2).

Bioinformatics tools were used to test the pathogenicity of the mutations, including PolyPhen-2 (<http://genetics.bwh.harvard.edu/pph2/>), SIFT (<http://sift.jcvi.org>), Mutation Taster (<http://www.mutationtaster.org>), UMD-Predictor (<http://umd-predictor.eu>), and Combined Annotation Dependent Depletion (CADD) (<http://cadd.gs.washington.edu/>)^[16-20]. In addition, the protein

Table 1. List of primers and PCR condition for confirmation of mutations

| Primer name | Primer sequence (5' to 3') | Annealing temperature (°C) | Extension (s) | Product size (bp) |
|------------------------|---|----------------------------|---------------|-------------------|
| LAMA2-F3 LAMA2-R3 | TCAGGTGAAATGTTGCCAATGAG TTTCTGACAGGCCATTTCACCG | 60 | 60 | 571 |
| LAMA2-F54 LAMA2-R54 | GAACATCCATTTAGACCAACCAG TGGATCACAATTCTAGGACTTC | 58 | 60 | 507 |
| LAMA2-F61 LAMA2-R61 | AGACTTCGACCTAAAACCTGACC TGACTTCCTATTCACCTATCAG | 58 | 60 | 523 |
| cDNA-F cDNA-R | ATATAGCAACTTCGTCTTCTGG TCTTGGTGCTGAATGACAGGT | 58 | 40 | 318-330 |

Table 2. A summary of mutation identified in the *LAMA2* gene

| Patient | Nucleic acid alternation | Amino acid alternation | Location | Zygosity | Affected domain | GenBank accession No. | ClinVar accession |
|---------|--------------------------|------------------------|---------------|----------|-----------------|-----------------------|-------------------|
| 1 | c.8665G>A | Gly2889Arg | Exon61 | Hom. | LamG4 | KY054725 | SCV000323176.1 |
| 2 | c.397-4_c.478del | - | Intron3_Exon4 | cHet. | LamG2 | KY100117 | SCV000590914.1 |
| | c.7452-1G>A | - | Intron53 | cHet. | LamNT | KY100118 | SCV000590915.1 |
| 3 | c.8665G>A | Gly2889Arg | Exon61 | Hom. | LamG4 | | |

Hom, homozygous; Het, heterozygous; cHet, compound heterozygous; Lam, laminin; LamNT, laminin N-terminal domain

modeling was performed based on the PDB 5IK7, as a template, to construct a model for the mutation analysis using SWISS-MODEL^[21,22].

RESULTS

Clinical description

Patient 1, a seven-year-old boy, who belonged to a consanguineous couple, was born by normal delivery. His mother experienced pregnancy with intrauterine fetal death. Initial symptoms arisen in him since birth included muscle weakness, inactivity, and hypotonia. At the age of ten months, concentrations of lactate dehydrogenase, CK, and aldolase were found to be 2005 IU/l (normal range 180–430 U/L), 1248 U/l (normal range 200–400 U/l), and 13.9 IU/l, respectively. Electromyography (EMG) results showed low amplitude and duration of the motor unit action potential (MUAP). The CK and aldolase levels were measured to be 2136 U/l and 12 U/l, respectively, when the patient was two years old. The MRI of the brain was normal at one year of age, and there was no history of seizure. At the age of two years and six months, immunohistochemical (IHC) analysis results showed weak and patchy sarcolemmal labeling with merosin antibody. Muscle biopsy results showed severe myopathic atrophy with endomysial fibrosis, compatible with muscular dystrophy. At age seven, he had kyphosis, short elbow, and contractures of elbow and wrist. The CK and aldolase levels decreased to 523 U/l and 5.5 U/l, respectively (Table 3). He attended a regular school having normal intelligence (with IQ score estimated to be 160). Based on clinical and biochemical finding, MDC1A was proposed.

Patient 2 was a five-year-old boy who was delivered via caesarean section at full-term and belonged to a non-consanguineous marriage. At the time of birth, the child manifested hypotonia and a myopathic face. There was no history of CMD in the family. At the age of five months, the concentrations of lactate dehydrogenase, CK, and aldolase were found to be 871, 1762, and 21 U/l, respectively. Motor and sensory nerve conduction results were normal with no evidence of peripheral neuropathy. The EMG results showed

moderate positive sharp waves, fibrillation, low amplitude, and duration of motor unit activities. The EMG, motor, and sensory conduction analyses proposed a diagnosis of the spinal muscular atrophy, and due to the short duration and low amplitude of the motor unit, occurrence of congenital myopathy was not ruled out in this case. At age three, the genetic test result was negative for *SMN1* gene using the multiplex ligation-dependent probe amplification method. At age four, the result of muscle biopsy analysis was compatible with the muscular dystrophy, and the IHC study of the sarcolemmal proteins showed a loss of labeling of all muscle fibers and nerve bundles with merosin antibody (Table 3). At age five, clinical examination showed kyphoscoliosis and contracture of elbow and wrist. Considering the results, a genetic study of the *LAMA2* gene was suggested.

Patient 3 was a six-year-old boy born into healthy consanguineous parents. He showed hypotonia since birth. The CK and aldolase were found to be 6304 and 44 U/l, respectively. At the age of five months, the result of muscle biopsy and IHC tests demonstrated dystrophic changes. Then MRI study of the brain was suggested for the patient in which was normal at the age of six months. Based on clinical and biochemical finding, merosin deficiency was proposed, and genetic test for the *LAMA2* gene was recommended. At the age of six, he had kyphosis, and cognitive function was normal with no history of seizure (Table 3).

Sequencing results

The biochemical analysis showed a high level of the serum CK in both patients. The molecular analysis results revealed pathogenic variants in the *LAMA2* gene. In patients 1 and 3, a known missense mutation, c.8665G>A (p.G2889R), was identified, in which was segregated within the families. In patient 2, two novel splice site mutations, c.397-4_c.478del and c.7452-1G>A, were found in *LAMA2*, as a compound heterozygote (Table 2). The segregation analysis in patient 2 revealed that compound heterozygote mutation was in *trans* status. He had inherited c.397-4_c.478del from his father and c.7452-1G>A from his mother. The frequencies of identified variants are very low in normal population or absent in databases

Table 3. A summary of patients under study, including age of onset, biochemical analysis, clinical examination, and muscle biopsy results

| Patients | Gender | Age (y) | Age at follow-up (months) | Age of onset | Consanguinity | Prominent symptoms | MRI before the age one | CK (U/l) [#] | LDH (U/l) | Aldolase (U/l) | Muscle biopsy/IHC |
|----------|--------|---------|---------------------------|--------------|---------------|--|------------------------|-----------------------|-----------|----------------|----------------------|
| 1 | M | 7 | 10 | birth | Yes | Muscle weakness, inactivity, hypotonia, kyphosis | normal | 1248 | 2005 | 13.9 | Merosin positive CMD |
| 2 | M | 5 | 5 | birth | No | Hypotonia, myopathic face, kyphoscoliosis | normal | 1762 | 871 | 21.0 | Merosin positive CMD |
| 3 | M | 6 | 5 | birth | Yes | Hypotonia, kyphosis | normal | 6304 | NA | 44.0 | Merosin positive CMD |

[#] CK normal range: 200-400 U/l depending on the laboratory^[11]. NA, not assigned

In this study, c.8665G>A was found in two affected patients with MCDA1 in homozygous state. According to the American College of Medical Genetics and Genomics guideline (ACMG), c.8665G>A variant was first classified as the variant of likely pathogenic mutation in patient 1 and patient 2. This mutation has also been reported for the first time as a pathogenic mutation in an affected patient with MCDA1 in homozygote status^[14]. c.8665G>A is a missense mutation that results in the substitution of Arg amino acid at conserved position 2889. Its frequency in population databases, including dbSNP (<https://www.ncbi.nlm.nih.gov/SNP>), ExAC ([exac. Broadinstitute.org](http://exac.broadinstitute.org)), 1000 genomes (<http://www.internationalgenome.org/>), gnomAD (gnomad.broadinstitute.org/), Iranome ([www.iranome. ir](http://www.iranome.ir)), and in-house database of WES was very low. PolyPhen-2 and SIFT, MutationTaster, and UMD-Predictor predicted that this variant was damaging, causes disease, and is pathogenic, respectively. According to the crystal structure of LG4 domain (pdb 5IK8), protein modeling showed that the p.G2889 is a buried amino acid in the 3D structure of the protein, which is conserved among different species (Fig. 1A), as well as human LG domains (Fig. 1B)^[23]. The C- terminus of *LAMA2* consists of five laminin G domains that form the globular part of the laminin, which engage in network formation and cell-surface interaction^[21,24,25]. The modeling result showed that the substitution of Arg at position 2889 may affect the $\alpha 2$ laminin G4 structure and calcium-binding site, resulting in the disruption of binding site for heparin and dystroglycan molecules (Fig. 2). The result also suggested that this mutation

In this study, we reported biochemical and genetic data obtained from three Iranian patients with MDC1A (Table 2). The patients in this study had a severe phenotype of MDC1A with normal cognitive function. The patients manifested hypotonia, muscle weakness, high levels of CK, and positive results in the muscle biopsy IHC studies. The absence of laminin $\alpha 2$ antibody in muscle fibers, nerves, and skin biopsy is useful for differential diagnosis of *LAMA2*-related disorder versus α DG-related disorder (Alpha dystroglycan-related dystrophies)^[3]. The molecular analyses of the patients identified a known mutation, c.8665G>A (p.G2889R), in two patients and a novel compound heterozygous mutation, including c.397-

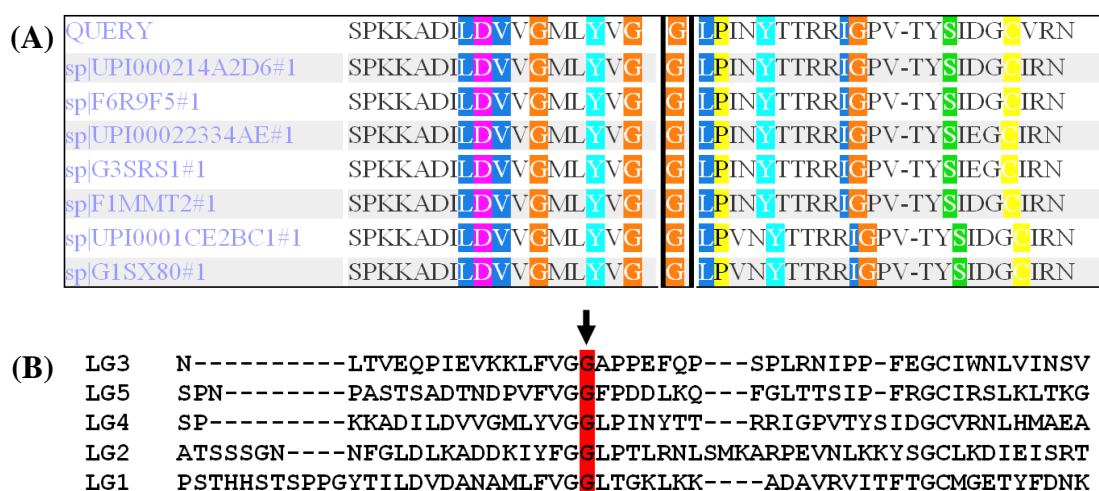

Fig. 1. Conservation analysis of amino acid sequences among different species (A) and LG domains (B). The p.G2889R variant site is located in a highly conserved amino acid position among different species (marked with a black box in A). Figure 1B shows the conservation of p.G2889R among LG domains from LG1 to LG5 domains (highlighted in red).

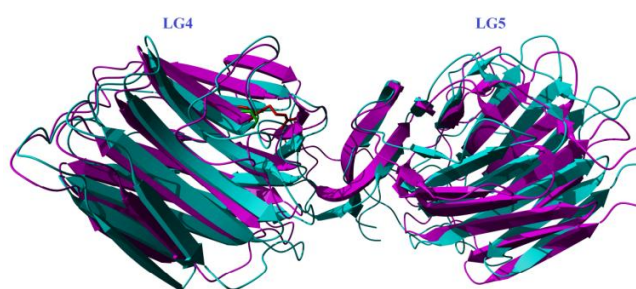

Fig. 2. A model of the p.G2889R mutation. Wild type residue (in green) and mutated residue (in red) are shown based on PDB 5IK8.

may be a common mutation among Iranian patients, and/or it may show ancestral relationship among MCDA1 patients. Therefore, evidence mentioned above suggested c.8665G>A as a variant of pathogenic mutation.

In patient 2, the c.397-4_c.478del splicing mutation is an 86-bp deletion at the DNA level that may cause the skipping of exon-4 or nonsense-mediated mRNA decay, resulting in the disruption of the laminin N-terminal domain (LamNT, domain VI) or the truncated protein. The subsequent RT-PCR analysis suggested that c.7452-1G>A, in patient 2, may cause the skipping of exon-54 (Fig. 3), which affects the $\alpha 2$ laminin G2 domain. This mutation along with c.397-4_c.478del together with c.397-4_c.478del caused the disease in patient 2. Compound heterozygous mutation has previously been reported in a severe form of CMD^[26].

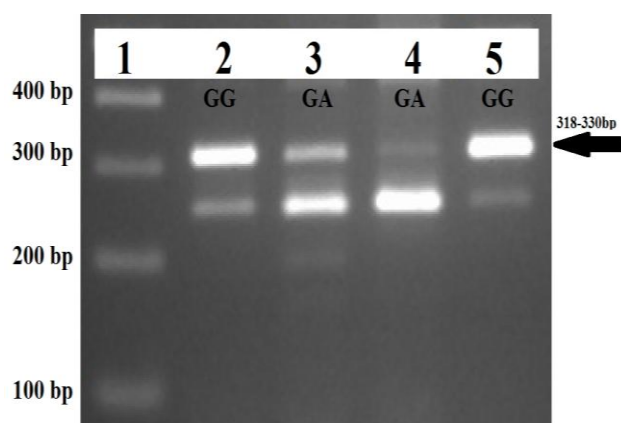

Fig. 3. The result of the partial *LAMA2*-cDNA analysis for the c.7452-1G>A splicing mutation. Lane 1, a 100-bp DNA ladder; Lane 5, *LAMA2* normal control with wild-type genotype GG for c.7452-1G>A variant. Arrow shows normal partial *LAMA2*-cDNA with the product size of 318-330 bp. Lane 2 (father) has a wild-type genotype GG, while both lane 3 (mother) and lane 4 (patient) have heterozygotes genotype GA for c.7452-1G>A mutation. The arrow shows normal partial *LAMA2*-cDNA with the product size of 318-330 bp.

Regarding the analysis of known genes in CMDs, we can conclude that WES can be more beneficial and cost-effective than direct sequencing of large genes or NGS-targeted panels for identification of causal variants. The finding of this study demonstrated that the identified mutations were consistent with the diagnosis of MDC1A. The disease is very rare in Iran, and more studies are needed to provide extensive information about the mutation spectra of the *LAMA2* gene in this country. Our finding would be helpful in diagnosis, genetic counseling, and prenatal diagnosis.

ACKNOWLEDGMENTS

The authors would like to thank the patients' contribution to this study.

CONFLICT OF INTEREST. None declared.

REFERENCES

- Ip JJ, Hui PK, Chau MT, Lam WW. Merosin-deficient congenital muscular dystrophy (MDCMD): a case report with MRI, MRS and DTI findings. *Journal of radiology case reports* 2012; **6**(8): 1-7.
- Mostacciolo ML, Miorin M, Martinello F, Angelini C, Perini P, Trevisan CP. Genetic epidemiology of congenital muscular dystrophy in a sample from north-east Italy. *Human genetics* 1996; **97**(3): 277-279.
- Bönnemann CG, Wang CH, Quijano-Roy S, Deconinck N, Bertini E, Ferreiro A, Muntoni F, Sewry C, Béroud C, Mathews KD, Moore SA, Bellini J, Rutkowski A, North KN; Members of International Standard of Care Committee for Congenital Muscular Dystrophies. Diagnostic approach to the congenital muscular dystrophies. *Neuromuscular disorders* 2014; **24**(4): 289-311.
- Echenne B, Rivier F, Jellali AJ, Azais M, Mornet D, Pons F. Merosin positive congenital muscular dystrophy with mental deficiency, epilepsy and MRI changes in the cerebral white matter. *Neuromuscular disorders* 1997; **7**(3): 187-190.
- Xiong H, Tan D, Wang S, Song S, Yang H, Gao K, Liu A, Jiao H, Mao B, Ding J, Chang X, Wang J, Wu Y, Yuan Y, Jiang Y, Zhang F, Wu H, Wu X. Genotype/phenotype analysis in Chinese laminin- $\alpha 2$ deficient congenital muscular dystrophy patients. *Clinical genetics* 2015; **87**(3): 233-243.
- Geranmayeh F, Clement E, Feng LH, Sewry C, Pagan J, Mein R, Abbs S, Brueton L, Childs AM, Jungbluth H, De Goede CG, Lynch B, Lin JP, Chow G, Sousa Cd, O'Mahony O, Majumdar A, Straub V, Bushby K, Muntoni F. Genotype-phenotype correlation in a large population of muscular dystrophy patients with *LAMA2* mutations. *Neuromuscular disorders* 2010; **20**(4): 241-250.

7. Turner C, Mein R, Sharpe C, Love DR. Merosin-deficient congenital muscular dystrophy: A novel homozygous mutation in the laminin-2 gene. *Journal of clinical neuroscience* 2015; **22**(12): 1983-1985.
8. Gavassini BF, Carboni N, Nielsen JE, Danielsen ER, Thomsen C, Svenstrup K, Bello L, Maioli MA, Marrosu G, Ticca AF, Mura M, Marrosu MG, Soraru G, Angelini C, Vissing J, Pegoraro E. Clinical and molecular characterization of limb-girdle muscular dystrophy due to LAMA2 mutations. *Muscle and nerve* 2011; **44**(5): 703-709.
9. Løkken N, Born AP, Duno M, Vissing J. LAMA2-related myopathy: Frequency among congenital and limb-girdle muscular dystrophies. *Muscle and nerve* 2015; **52**(4): 547-553.
10. Ding J, Zhao D, Du R, Zhang Y, Yang H, Liu J, Yan C, Zhang F, Xiong H. Clinical and molecular genetic analysis of a family with late-onset LAMA2-related muscular dystrophy. *Brain and development* 2016; **38**(2): 242-249.
11. Quijano-Roy S, Sparks SE, Rutkowski A. LAMA2-related muscular dystrophy. Retrieved at: <https://www.ncbi.nlm.nih.gov/books/NBK1116>.
12. Dua Puri R. Next generation sequencing in the clinic. *Indian journal of pediatrics* 2016; **83**(4): 281-282.
13. Bhowmik AD, Dalal AB, Matta D, Sundaram C, Aggarwal S. Targeted next generation sequencing identifies a novel deletion in LAMA2 gene in a merosin deficient congenital muscular dystrophy ptient. *Indian journal pediatrics* 2016; **83**(4): 354-355.
14. Fattahi Z, Kalhor Z, Fadaee M, Vazehan R, Parsimehr E, Abolhassani A, Beheshtian M, Zamani G, Nafissi S, Nilipour Y, Akbari MR, Kahrizi K, Kariminejad A, Najmabadi H. Improved diagnostic yield of neuromuscular disorders applying clinical exome sequencing in patients arising from a consanguineous population. *Clinical genetics* 2017; **91**(3): 386-402.
15. Miller SA, Dykes DD, Polesky HF. A simple salting out procedure for extracting DNA from human nucleated cells. *Nucleic acids research* 1988; **16**(3): 1215.
16. Adzhubei IA, Schmidt S, Peshkin L, Ramensky VE, Gerasimova A, Bork P, Kondrashov AS, Sunyaev SR. A method and server for predicting damaging missense mutations. *Nature methods* 2010; **7**(4): 248-249.
17. Ng PC, Henikoff S. SIFT: Predicting amino acid changes that affect protein function. *Nucleic acids research* 2003; **31**(13): 3812-3814.
18. Schwarz JM, Rodelsperger C, Schuelke M, Seelow D. MutationTaster evaluates disease-causing potential of sequence alterations. *Nature methods* 2010; **7**(8): 575-576.
19. French B, Farjah F, Flum DR, Heagerty PJ. A general framework for estimating volume-outcome associations from longitudinal data. *Statistics in medicine* 2012; **31**(4): 366-382.
20. Salgado D, Desvignes JP, Rai G, Blanchard A, Miltgen M, Pinard A, Lévy N, Collod-Bérout G, Bérout C. UMD-predictor: a high-throughput sequencing compliant system for pathogenicity prediction of any human cDNA substitution. *Human mutation* 2016; **37**(5): 439-446.
21. Tisi D, Talts JF, Timpl R, Hohenester E. Structure of the C-terminal laminin G-like domain pair of the laminin alpha2 chain harbouring binding sites for alpha-dystroglycan and heparin. *The EMBO journal* 2000; **19**(7): 1432-1440.
22. Biasini M, Bienert S, Waterhouse A, Arnold K, Studer G, Schmidt T, Kiefer F, Gallo Cassarino T, Bertoni M, Bordoli L, Schwede T. SWISS-MODEL: modelling protein tertiary and quaternary structure using evolutionary information. *Nucleic acids research* 2014; **42**(Web Server issue): W252-W258.
23. Briggs DC, Yoshida-Moriguchi T, Zheng T, Venzke D, Anderson ME, Strazzulli A, Moracci M, Yu L, Hohenester E, Campbell KP. Structural basis of laminin binding to the LARGE glycans on dystroglycan. *Nature chemical biology* 2016; **12**(10): 810-814.
24. Hohenester E, Tisi D, Talts JF, Timpl R. The crystal structure of a laminin G-like module reveals the molecular basis of alpha-dystroglycan binding to laminins, perlecan, and agrin. *Molecular cell* 1999; **4**(5): 783-792.
25. Wizemann H, Garbe JH, Friedrich MV, Timpl R, Sasaki T, Hohenester E. Distinct requirements for heparin and alpha-dystroglycan binding revealed by structure-based mutagenesis of the laminin alpha2 LG4-LG5 domain pair. *Journal of molecular biology* 2003; **332**(3): 635-642.
26. Pegoraro E, Fanin M, Trevisan CP, Angelini C, Hoffman EP. A novel laminin alpha2 isoform in severe laminin alpha2 deficient congenital muscular dystrophy. *Neurology* 2000; **55**(8): 1128-1134.